

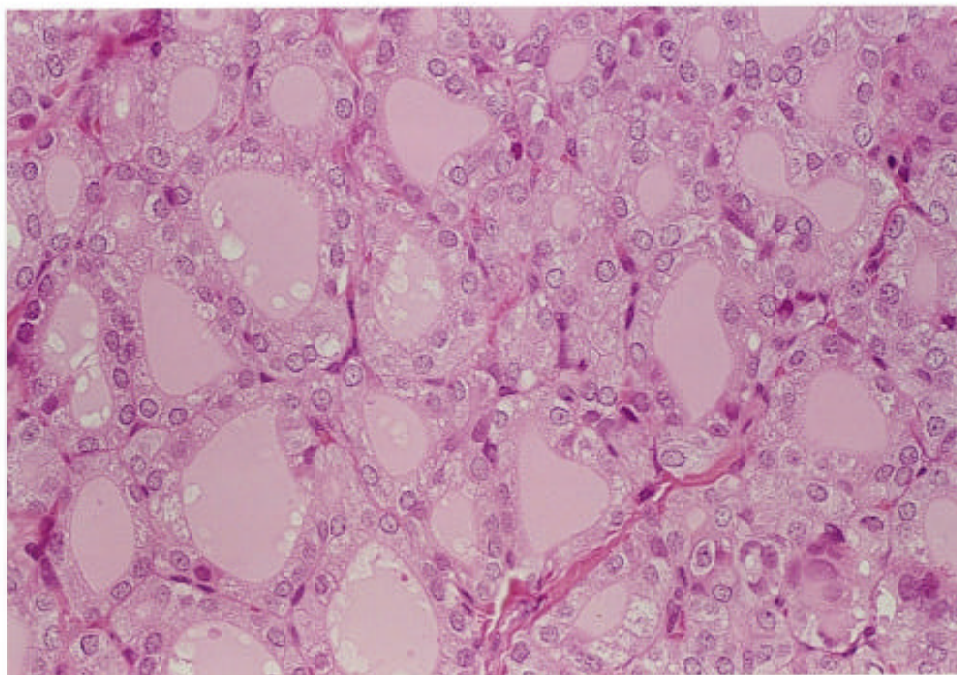


Photo. 21.
Control group, F1 Male, Animal No.10106-1 (Scheduled sacrifice)
Thyroid: No abnormality. (HE, x 400)

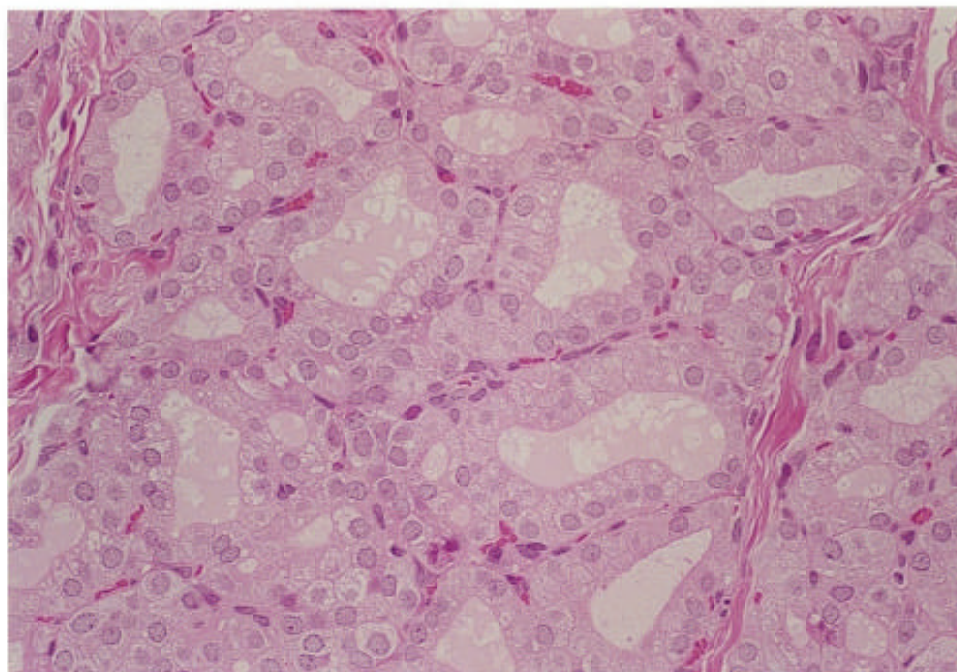

Photo. 22.
Lindane 300 ppm group, F1 Male, Animal No.10408-1 (Scheduled sacrifice)
Thyroid: Hypertrophy of the follicular epithelium. (HE, x 400)