

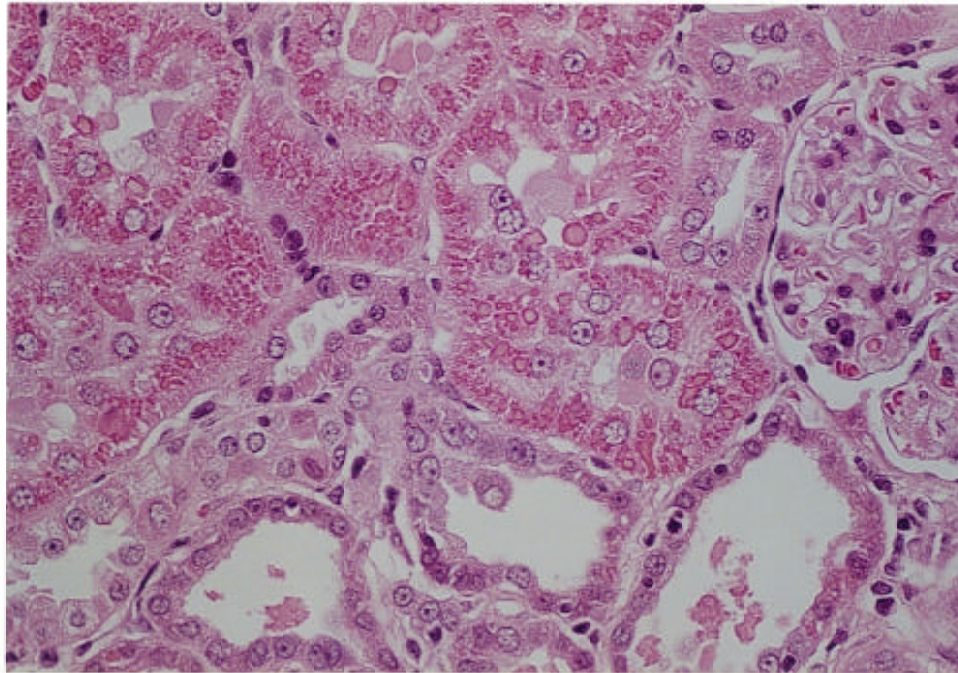


Photo. 17.
 Lindane 300 ppm group, F0 Male, Animal No.00402 (Scheduled sacrifice)
 Kidney: Severe hyaline droplets in the proximal tubular epithelium. (HE, x 400)

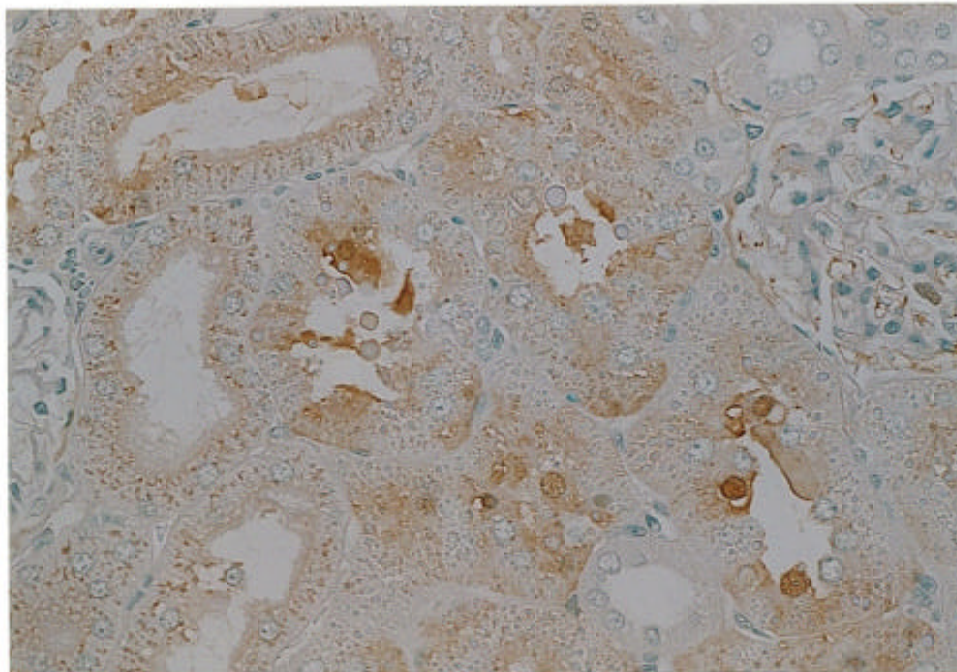

Photo. 18.
 Lindane 300 ppm group, F0 Male, Animal No.00402 (Scheduled sacrifice)
 Kidney: Hyaline droplets stain positively with anti alpha ₂U-globulin antibody.
 (Immunostaining, x 400)