

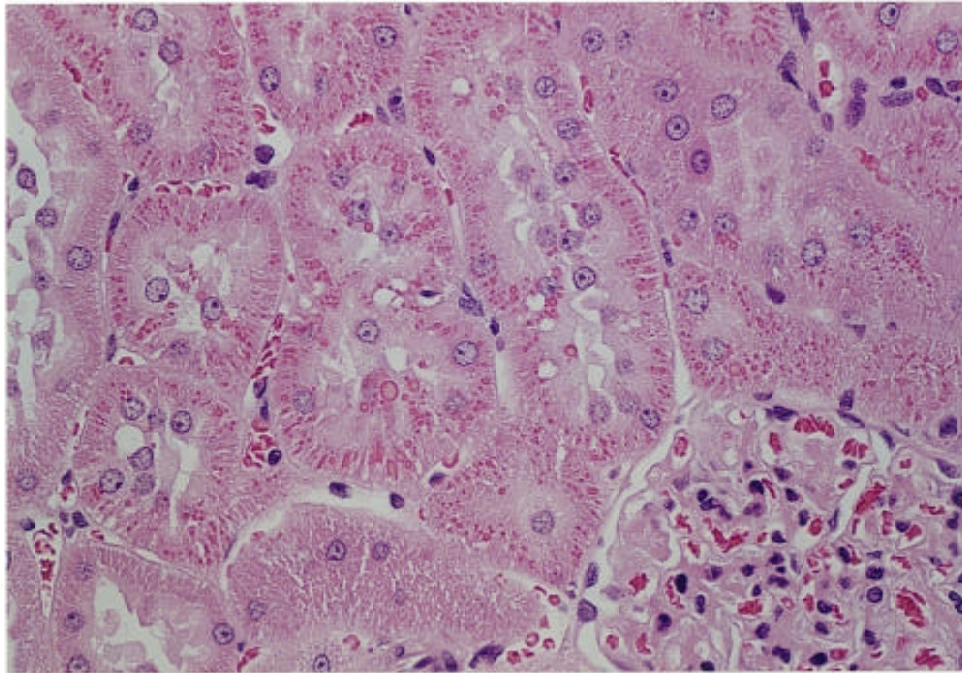


Photo. 13.
Control group, F0 Male, Animal No.00105 (Scheduled sacrifice)
Kidney: Slight hyaline droplets in the proximal tubular epithelium. (HE, x 400)

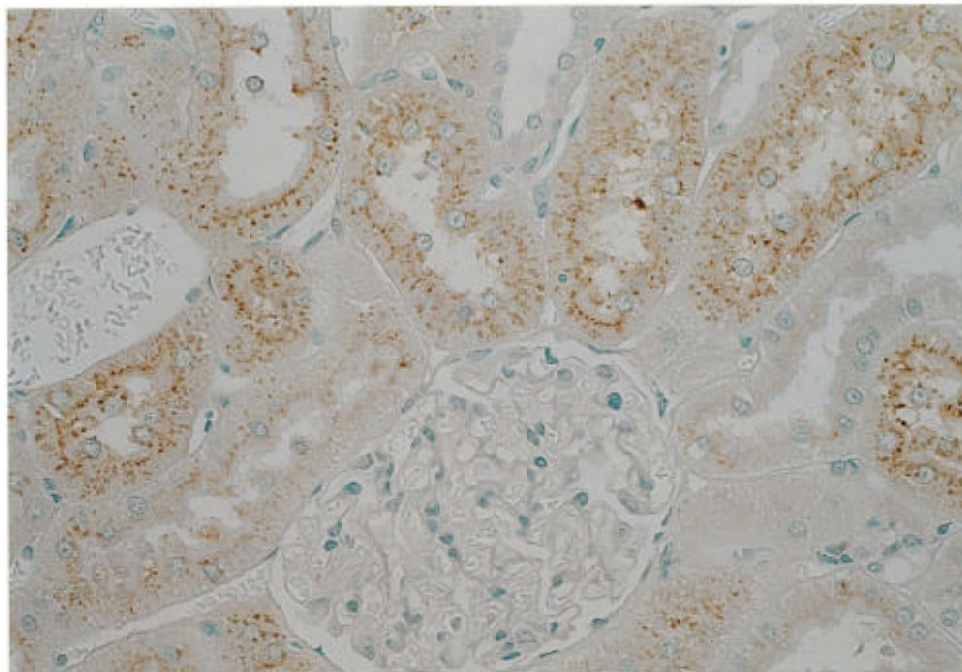

Photo. 14.
Control group, F0 Male, Animal No.00105 (Scheduled sacrifice)
Kidney: Hyaline droplets stain positively with anti alpha ₂-globulin antibody.
(Immunostaining, x 400)