

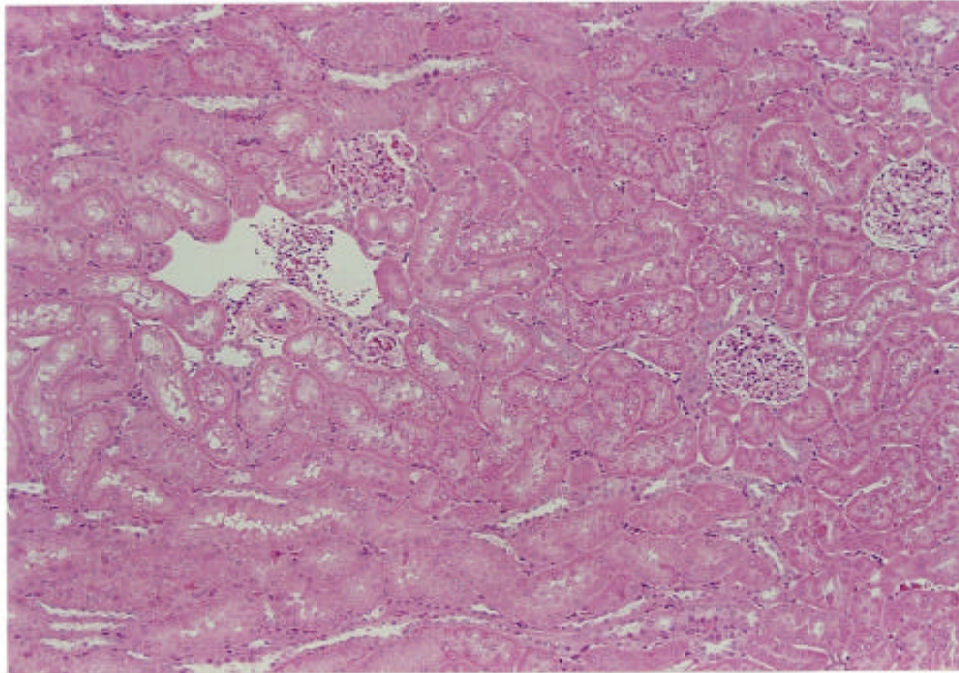


Photo. 11.
Control group, F1 Male, Animal No.10107-1 (Scheduled sacrifice)
Kidney: Slight hyaline droplets in the proximal tubular epithelium. (HE, x 100)

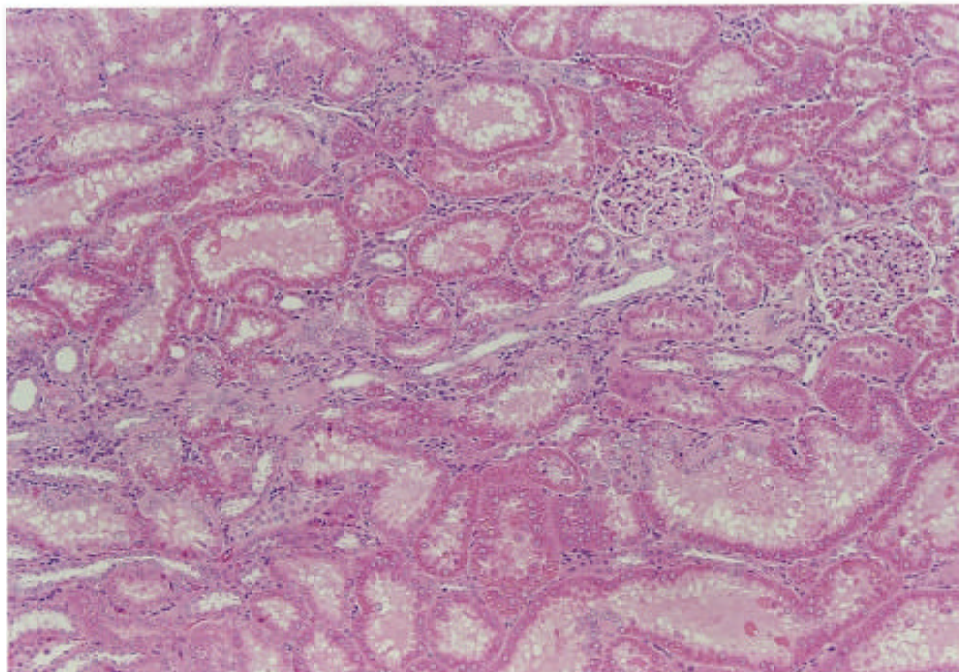

Photo. 12.
Lindane 300 ppm group, F1 Male, Animal No.10417-1 (Scheduled sacrifice)
Kidney: Severe hyaline droplets in the proximal tubular epithelium and basophilic tubules. (HE, x 100)