

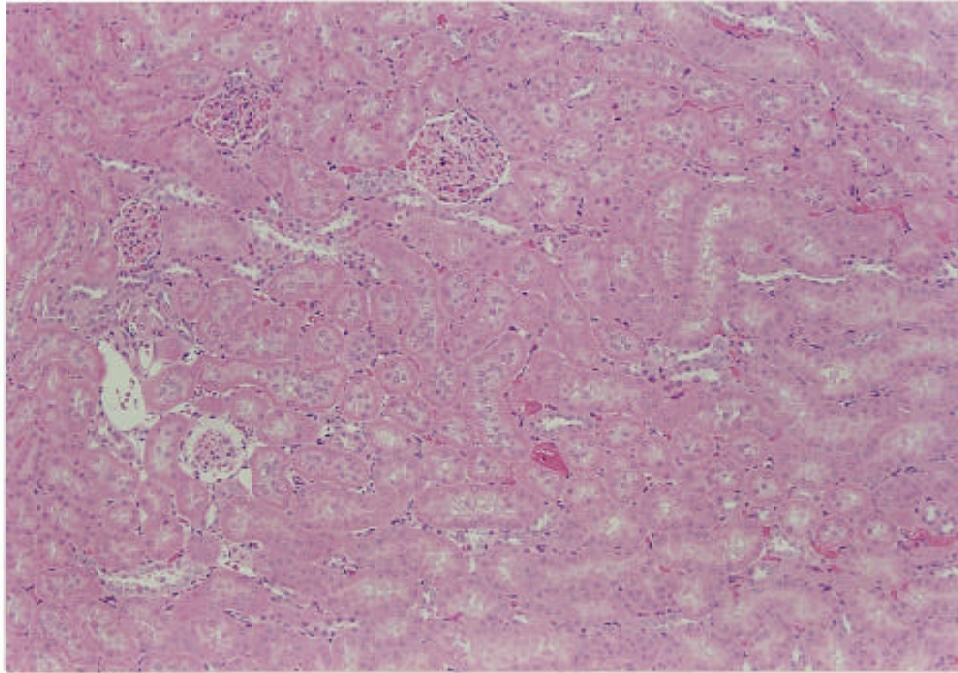


Photo. 9.
Control group, F0 Male, Animal No.00114 (Scheduled sacrifice)
Kidney: Slight hyaline droplets in the proximal tubular epithelium. (HE, x 100)

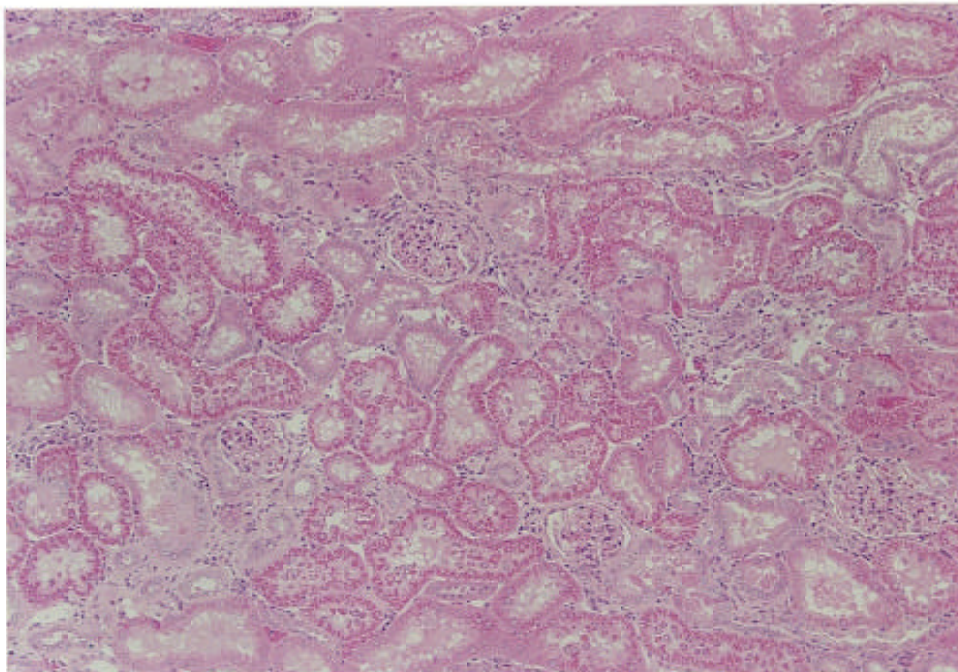

Photo. 10.
Lindane 300 ppm group, F0 Male, Animal No.00412 (Scheduled sacrifice)
Kidney: Severe hyaline droplets in the proximal tubular epithelium and basophilic tubules. (HE, x 100)