

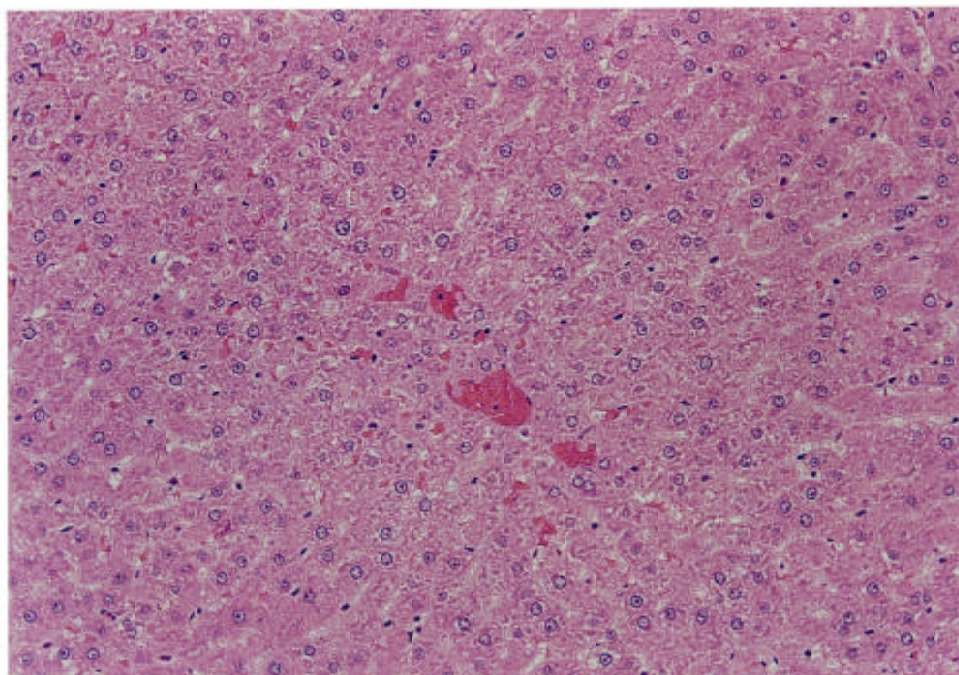


Photo. 5.
Control group, F1 Male, Animal No.10104-1 (Scheduled sacrifice)
Liver: No abnormality. (HE, x 200)

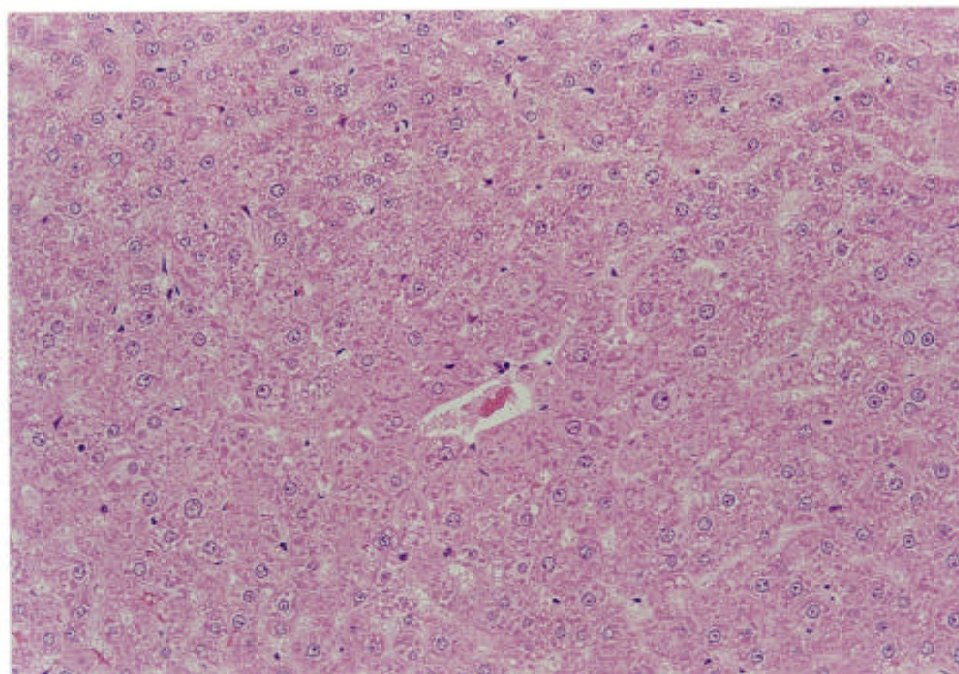

Photo. 6.
Lindane 300 ppm group, F1 Male, Animal No.10420-1 (Scheduled sacrifice)
Liver: Hypertrophy of the centrilobular hepatocyte. (HE, x 200)